



NOTES

PRE-EXCITATION DISORDERS

GENERALLY, WHAT ARE THEY?

PATHOLOGY & CAUSES

- Heart rhythm disturbances due to accessory pathway in conduction system that allows depolarization to bypass atrioventricular node and spread from atria to ventricles
- Accessory pathways can promote arrhythmias by two mechanisms
 - Acting as one limb of a reentrant circuit, with atrioventricular node acting as the other
 - Bypassing physiologic atrioventricular nodal delay → impulses reaching ventricle not regulated → very rapid ventricular responses in atrial arrhythmia setting such as atrial fibrillation, atrial flutter
- If ventricular rate becomes too high → ventricles don't have time to fill → low cardiac output → shock

SIGNS & SYMPTOMS

- Tachyarrhythmias → palpitations, chest discomfort, breath shortness, lightheadedness, syncope

DIAGNOSIS

- See individual disorders

TREATMENT

- Acute termination of preexcitation-associated arrhythmias
- Chronic prevention of preexcitation-associated arrhythmias

MEDICATIONS

- Acute termination
 - Adenosine**: short acting; causes transient heart block (↓ rate of diastolic depolarization, ↓ HR)
 - Diltiazem (Class IV)**: calcium channel blocker (↓ AV node conduction → ↓ HR)
- Chronic prevention
 - Amiodarone (Class III)**: slows conduction rate (↑ AP duration, ↑ QT interval)
 - Procainamide (Class 1A)**: slows conduction velocity (↑ AP duration, ↑ ventricular refractory period, ↑ QT interval)

OTHER INTERVENTIONS

- Acute termination
 - Vagal maneuver (carotid sinus massage/ Valsalva maneuver) → activates vagus nerve
 - Electrical cardioversion (if pharmacological treatment ineffective/ fast heart rate is poorly tolerated)
- Chronic prevention
 - Radiofrequency catheter ablation (definitive treatment)

VISIT...

LANZAROTE
Caliente.COM

AV REENTRANT TACHYCARDIA (AVRT)

osms.it/av-reentrant-tachycardia

PATHOLOGY & CAUSES

- Arrhythmia due to accessory pathway between atria and ventricles that allows electrical signal to move backwards

Orthodromic atrioventricular reentrant tachycardia (AVRT)

- Signal moves downward through atrioventricular node → ventricles contract → upward through accessory pathway → atria contract → moves back down atrioventricular node → etc.

Antidromic atrioventricular reentrant tachycardia (AVRT)

- Signal moves downward through accessory pathway → ventricles contract → upwards through atrioventricular node → atria contract → moves back down the accessory pathway → etc.

SIGNS & SYMPTOMS

- Tachyarrhythmias → palpitations, chest discomfort, breath shortness, lightheadedness, syncope

DIAGNOSIS

OTHER DIAGNOSTICS

ECG

- Orthodromic AVRT
 - Regular, narrow-complex tachycardia, P waves are typically retrograde in morphology and come after QRS complex
- Delta wave is not seen
- Antidromic AVRT
 - Regular, wide-complex tachycardia, P waves often not visible

TREATMENT

MEDICATIONS

- Acute termination
 - Adenosine, Diltiazem (Class III)
- Chronic prevention
 - Amiodarone (Class III), Procainamide (Class 1A)

OTHER INTERVENTIONS

- Acute termination
 - Vagal maneuver
 - Electrical cardioversion (if pharmacological treatment ineffective/ fast heart rate is poorly tolerated)
- Chronic prevention
 - Radiofrequency catheter ablation

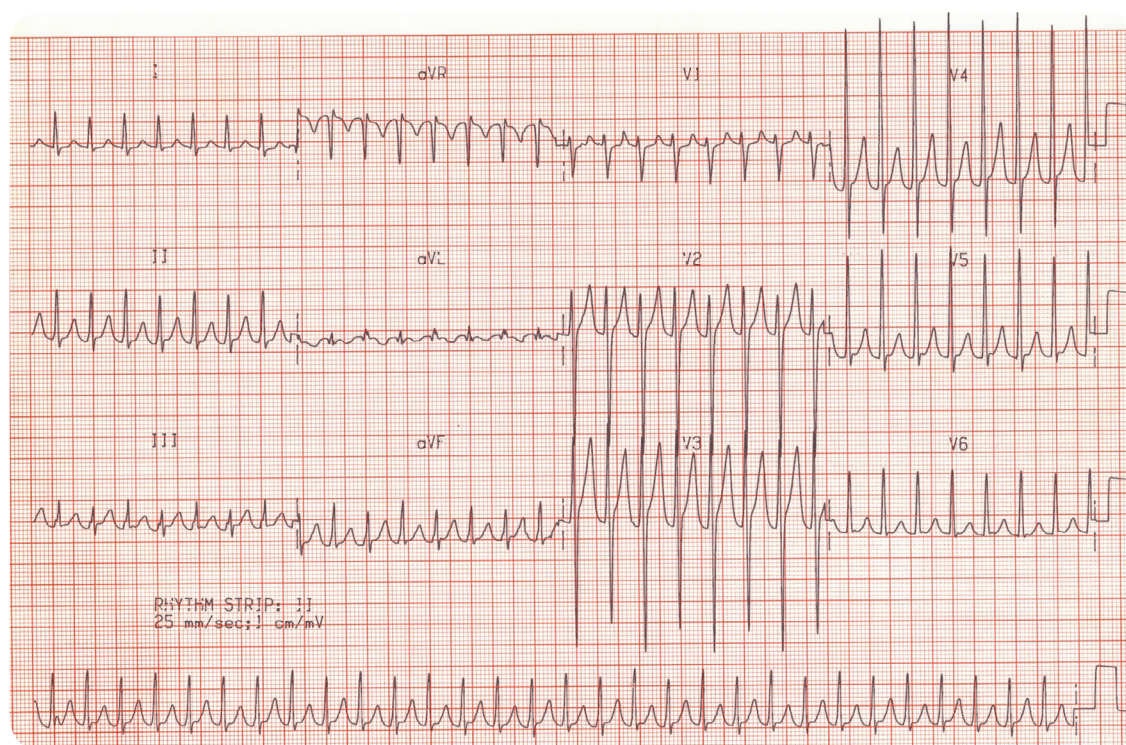

Figure 16.1 An electrocardiogram demonstrating orthodromic AVRT. Note the narrow QRS complexes and absence of a discernible P wave.

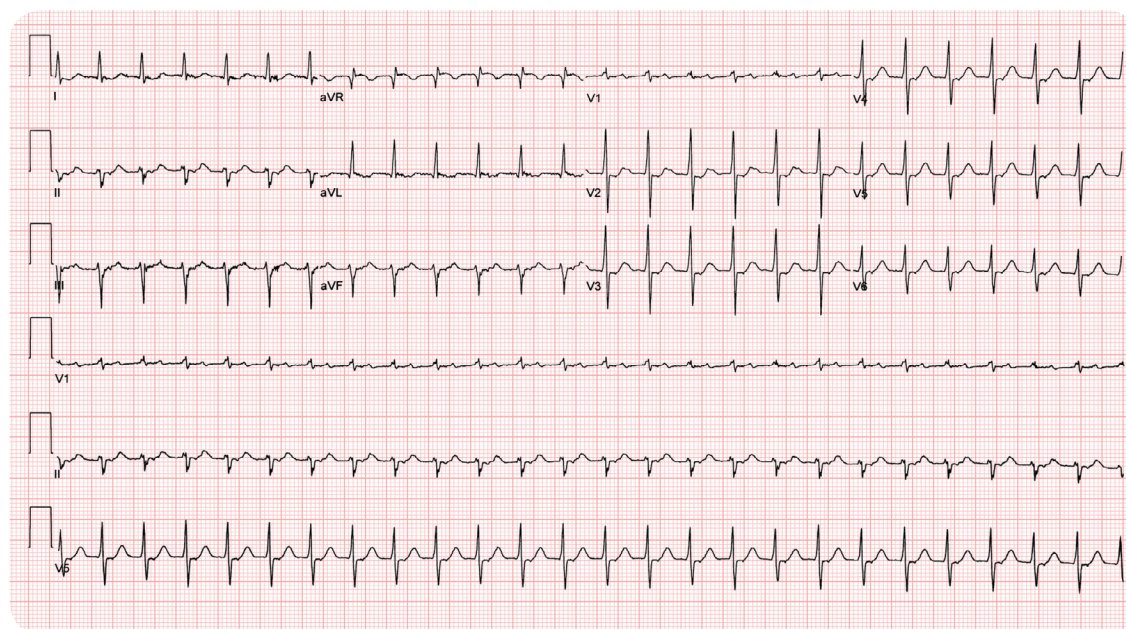

Figure 16.2 An ECG demonstrating orthodromic AVRT with regular, narrow-complex tachycardia with retrograde P waves visible just after the QRS complexes, most visible in leads II and V4-V6.

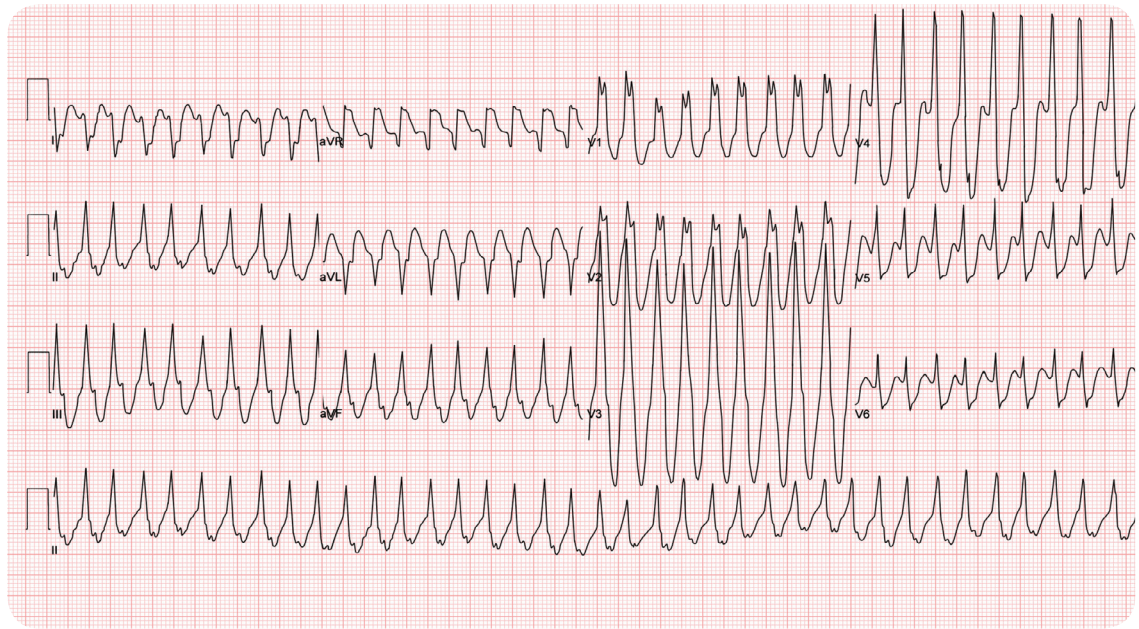

Figure 16.3 An ECG demonstrating antidromic AVRT. There is a regular, wide complex tachycardia that is usually indistinguishable from VT.

WOLFF-PARKINSON-WHITE SYNDROME

osms.it/wolff-parkinson-white-syndrome

PATHOLOGY & CAUSES

- Congenital accessory pathway conducts electrical signals between atria and ventricles → preexcitation, predisposes individuals to clinically significant arrhythmias up to sudden cardiac death
 - Though “bundle of Kent” is a common eponym for congenital accessory pathway, several different pathways can occur, most commonly direct atrioventricular connections, but also atriofascicular, nodofascicular, atrio-Hisian, etc.
 - Wolff-Parkinson-White pattern: benign asymptomatic form, solely described by compatible electrocardiographic changes

- Most common type of ventricular preexcitation syndrome
 - 0.1% of individuals have Wolff-Parkinson-White pattern, a small proportion of them develops syndrome

SIGNS & SYMPTOMS

- Tachyarrhythmias → palpitations, chest discomfort, breath shortness, lightheadedness, syncope

DIAGNOSIS

OTHER DIAGNOSTICS

ECG

- Short PR interval ($< 120\text{ms}$)
- Delta wave
 - Slurred upstroke of QRS
- Widening of the QRS complex ($> 110\text{ms}$)
- Secondary ST segment, T wave changes

TREATMENT

MEDICATIONS

- Acute termination
 - Adenosine, Diltiazem (Class III)
- Chronic prevention
 - Amiodarone (Class III), Procainamide (Class 1A)

OTHER INTERVENTIONS

- Acute termination
 - Vagal maneuver
 - Electrical cardioversion (if pharmacological treatment ineffective/ fast heart rate is poorly tolerated)
- Chronic prevention
 - Radiofrequency catheter ablation

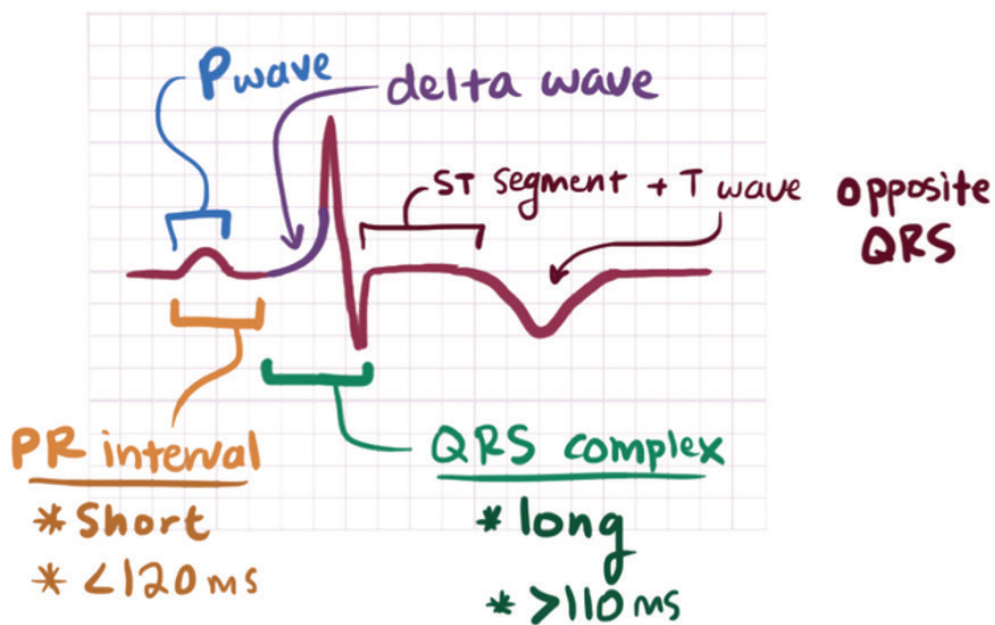

Figure 16.4 ECG pattern in Wolff–Parkinson–White syndrome.

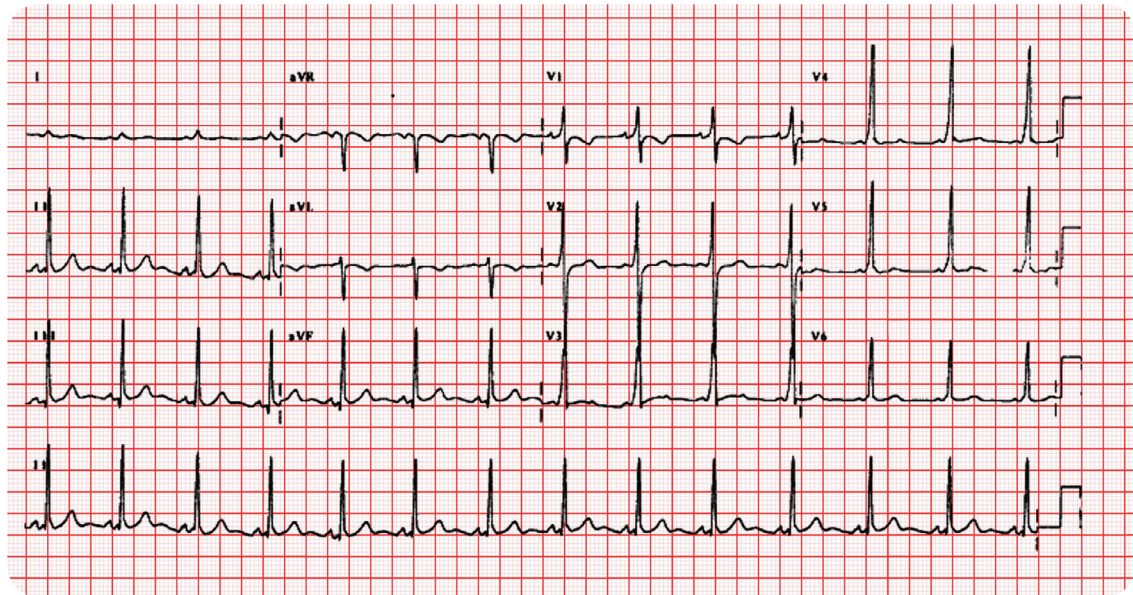

Figure 16.5 An ECG of an individual with Wolff-Parkinson-White syndrome (sinus rhythm). Delta waves are most visible in the V leads.

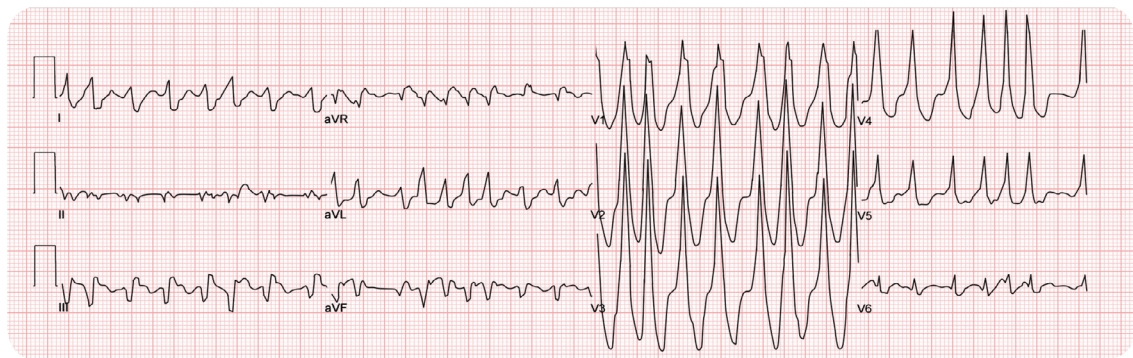

Figure 16.6 An ECG demonstrating “pre-excited a-fib” or atrial fibrillation in a person with Wolff-Parkinson-White. It’s an irregularly irregular wide-complex rhythm with no discernible P waves.